

# Prenatal Development of the Pars Intermedia of the Pituitary Gland in the Water Buffalo (*Bubalus bubalis*).

Hossam Attia<sup>a,\*</sup>, Mohamed Alkafafy<sup>b)</sup>, Reda Rashed<sup>c)</sup>

<sup>a)</sup> Department of Histology and Cytology, Faculty of Veterinary Medicine, Benha University, Egypt

<sup>b)</sup> Department of Cytology and Histology, Faculty of Veterinary Medicine, Minufiya University, Sadat City Branch, Egypt

<sup>c)</sup> Department of Anatomy and Embryology, Faculty of Veterinary Medicine, Minufiya University, Sadat City Branch, Egypt

With 3 figures

Received February, Accepted for publication March 2010

## Abstract

This study was carried out on pituitary glands collected from buffalo embryos and fetuses with a crown vertebral rump length (CVRL) ranging from 1.5 to 95 cm. The specimens were immediately immersed in the fixatives at least 3 days and paraffin embedded for routine histological work. The primordia of the pars intermedia (PI) appeared at 1.5 cm CVRL as group of undifferentiated mesenchymal cellular band. This band was completely enclosing the pars nervosa (PN) at 3.2 cm CVRL. It appeared thick ventrally around the bottom of the PN. It was separated from the pars distalis (PD) via the hypophyseal cleft and from the neural lobe via thick reticular connective tissue fibers. These cells were differentiated to chromophils and chromophobes at 24 cm CVRL. The chromophils were exclusively basophils. Melanotrophs (MSH-cells) began to appear as polyhedral cells; seen scattered among the follicular cells at 35 cm CVRL. Adrenocorticotrophs (ACTH-cells) first

appeared at 75 cm CVRL. The numbers of MSH- and ACTH-cells increased toward the full term age. In conclusion, this numerical increase might prepare the foetal adrenals to face the stresses during and after parturition; and the foetal skin to protect itself (by melanin) from the solar insults.

## Key words

Pituitary gland, Water buffalo, Pars intermedia, Prenatal development

## Introduction

The pars intermedia (PI), as one of the three compartments of the pituitary gland (Dellmann, 1998; Dorton, 2000), exists during developmental stages in most vertebrates including the human fetus. In the adult human, the PI is no longer identifiable as a distinct layer (Dellmann, 1998). However, isolated groups of such cells can be found invading a short distance in the pars nervosa (PN). On the other hand, it is large especially in the camel and llama (Martin, 1976).

The PI lies adjacent to the neural lobe; from which it is incompletely separated by a thin layer of connective tissue (CT), while it is separated from the PD by the hypophyseal cleft (Dianne et al., 2006) or cavum which is usually filled with colloid material (Perry et al., 1981; Prasad and Singh, 1980). However, it was reported that the PD is being separated from the PI by a narrow band of CT, which is intermittently broken with vesicles of different sizes (Salama and Deeb, 1975). The PI contains three types of cells: basophils, chromophobes, and cells forming the colloid-filled cysts (Perry et al., 1981). These cysts are the remnants of Rathke's pouch.

The development of PI was extensively studied in fishes (Amano et al., 2005; Einarsdóttir et al., 2006), amphibians (Heer et al., 2009; Kawamura and Kikuyama, 1998), reptiles (Batista et al., 1989; Ferrandino and Grimaldi, 2004), rodents (Boer et al., 1980; Dupouy and Dubois, 1975; Eurenus and Darskar, 1975; Negm, 1970; Wilson and Morgan 1980), rabbit (Chatterjee, 1976), dog (Sasaki and Nishioka 1998), sheep (Liggins, 1968; Silman et al., 1979) pig (Sasaki et al., 1992), camel (El-Gharbawy, 1990) and human (Dubois, 1973, Solov'ev et al., 2008).

Little information is available about the development of the PI in the water buffalo. Thus, in a continuing study of the ontogeny of the pituitary gland in the buffalo (Attia, 2008), the present study aimed to shed light on the prenatal development of the PI in this economically important species.

## Materials and methods

The pituitary glands of 70 buffalo embryos and fetuses with their CVRL ranging from 1.5 to 95 cm were collected from many abattoirs in Cairo, Kalyobia and Giza Governorates. The embryos and fetuses were freed from their embryonic membranes just after collection and carefully examined for exclusion of any abnormalities. While the embryos with CVRL ranged from 1 to 6 cm were taken as a whole to the fixatives, the heads from fetuses with CVRL ranged from 7 to 95 cm were cut and opened and the pituitary glands were carefully removed and immediately immersed in the fixatives. Different fixatives were used; Susa, Bouin's and Neutral buffered formalin. The specimens were dehydrated, cleared, embedded in paraffin and sagittally sectioned. The specimens were stained with general, special and histochemical stains. These included Harris haematoxylin, Lead haematoxylin, Crossman's tri-chrome stain, Gomori reticulin method, Periodic acid Schiff, Alcian blue, Alcian blue/ PAS, Acid fuchsin aniline blue, Bromin-Alcian blue-Orange G-Fuchsin (BR-AB-OFG) method and Peracetic acid Alcian blue PAS orange G method (PA-AB-PAS-OG). These methods were after Bancroft et al., (1994).

The adrenocorticotrophs (ACTH-cells) and melanotrophs (MSH-cells) were counted in 5 different tissue sections for each age (35-95 cm CVRL) group. For each section, cells were counted in 10 fields ( $\times 10$ ) and the mean value for each section was calculated. The

numbers (means  $\pm$  SD)<sup>1</sup> of cells were then calculated for each age group (table 1). Photomicrographs of the PI were captured and processed by an image processing program.

## Results

The primordia of the PI appeared as early as at 1.5 cm CVRL as an evagination from the stomatodoeum (Rathk's pouch) represented by group of undifferentiated mesen-chymal cells (Fig 1a). A pronounced cellular proliferation was more evident in the posterior wall of Rathk's pouch than in its other regions. The cells increased in size and the PI appeared as a thin band surrounding the PN (Fig 1b). The blood vessels and the fine collagen fibres began to appear at the margin between PN and PI and separate the PI from the architecture of the PN (Fig 1b). These cells were characterized by deeply stained cytoplasm and large central nuclei. Some cells appeared with irregular outline. The nuclei were spherical with peripheral condensed chromatin granules and a prominent nucleolus. Other cells contained more nucleoli at 4.5 cm CVRL. These cells were located under-neath the epithelium of the hypophyseal cleft. Mitotic figures were prominent at this stage (Fig 1c). The cells lining the hypophyseal cleft start to differentiate to columnar epithelium (Fig 1d).

At 14-18 cm CVRL, the undifferentiated cells of the PI increased in size and number.

These cells were arranged in the form of short cords or single cells with granular acidophilic cytoplasm (Fig 1e). The staining intensity of these cells was less than the neighbouring cells in PN.

At 24 cm CVRL, two types of cells were observed in the PI, chromo-phils and chromophobes. Chromo-phils were only basophilic with oval to ovoid centrally located nuclei. These cells were arranged perpendicular to the cleft in the form of light and dark islands of cells (Fig 1f).

At 30-50 cm CVRL, The cells of the PI were arranged in the form of irregular anastomosing cords or follicles surrounded by CT. Poly-hedral cells with oval or spherical, centrally located nuclei and slightly basophilic cytoplasm were seen among the follicular cells representing the melanotrophs (Fig 2a). Chromophobes were spherical or oval cells scattered along with the basophilic cells in the follicles with unstained cytoplasm and vesicular eccentric nuclei (Fig 2b).

At 60-80 cm CVRL, the melanotrophs increased in number and size and appeared in the form of collected groups or follicles (Fig 2c). The follicles separated from each others by CT septa that seem to divide the PI into incomplete compartments (Fig 2d, 3c). Tall columnar cells with oval nuclei and granular cytoplasm were appeared at 75 cm CVRL that represent the ACTH

---

<sup>1</sup> Microsot\_Excel 2003 program

cells (Fig 2e, 3a). These cells were concentrated in the parts of the PI next to the PN and stained dark blue or black with lead haematoxylin. Thick CT fibers separated the PN from the PI (Fig 2f, 3c).

At 90-95 cm CVRL, the PI appeared as thin band of tissue completely surrounding the PN. It appeared thick at the parts that surround the bottom of the PN. Blood capillaries were rarely distributed among the follicles while it appeared numerous at the junction between the PN and PI (Fig 2f). The cells of the PI appeared oval, columnar or poly-gonal in shape with large centrally located nuclei and prominent one or two nucleoli (Fig 3b). Melanotrophs appeared as large polyhedral cells that were distributed among the follicles (Fig 3b). The cells of the PI showed variable PAS reactivity (Fig 3d). The ACTH and MSH cells represented the bulk cells of the PI while the chromophobes represented the less frequent cell type. The numbers of adrenocorticotrophs & melanotrophs increased toward the full term age (table 1). A structureless homogenous mass (colloid) was located in the center of the follicles especially in full term fetuses (Fig 3e, 3f).

## Discussion

The primordia of the PI appeared at 1.5 cm CVRL as evagination from the stomatodoeum in the form of undifferentiated mesenchymal cells. The current study was in accord with previous works recorded in buffalo

(Wahba, 1985), in camel (El-Gharbawy, 1990) and in rat (Negm, 1970). PI of water buffalo enclosed the PN completely from all sides. This observation goes in line with that described by Salama and Deeb (1975), Prasad and Singh (1980) and Wahba, (1985) in the buffalo and Paino et al., (1981) in cattle. Similar findings were also described in other mammals as in musk shrew (Naik and Dominic, 1972). In the sheep the PI appeared as a compact, incompletely lobulated V-shaped region confined between PD and PN, and is closely associated with the PN (Perry et al., 1981).

The PI was separated from the PD by a prominent epithelium-lined, amorphous material-containing hyp-ophyseal cleft. In areas where the cleft space was absent, the junction between the PI and PD was not clearly defined. Similar observations were reported by Jubb and McEntee (1955); Salama and Deeb (1975) and Prasad and Singh (1980), but it differed in other mammals as in musk shrew, in which the hypo-physeal cleft separated the PI from the PN anteriorly and ventrally (Naik and Dominic, 1972).

Moriarty and Moriarty (1973) observed the ACTH- and MSH-cells in the rat intermediate lobe by using the peroxidase-antiperoxidase complex-unlabeled antibody technique. MSH-cells are most abundant in all domestic mammalian species (Dellmann, 1998). The PI produces MSH, which causes the expansion of melanocytes in amphibian and possibly stimulates the melanocytes in mammals (Dellmann,

1998). In the present study, the melanotrophs firstly appeared at 35 cm CVRL while the adrenocorticotrophs appeared at a later stage (75 cm CVRL).

Although the region of the CT septum confined between the PI and the PN is richly vascularized, blood vessels were rarely observed in the PI. It is presumed that the PI is adequately nourished by diffusion from these nearby vessels (Howe and Maxwell, 1968). It is worth noted that the fenestrated blood vessels were not observed in the rabbit PI until five months after birth (Chatterjee, 1976).

The parenchyma of the PI was entirely devoid of acidophils. It consisted mainly of two types namely, basophils and chromo-phobes. The latter cells are small and have small mostly spherical nuclei (Salama and Deeb, 1975 and Wahba, 1985). On the other hand El-Gharbawy, (1990) reported acidophils located among the follicles near the hypophyseal cleft.

The basophilic cells were cuboidal or columnar cells arranged in groups with small patches of colloid present in the lumen. Their nuclei were oval to spherical and some of them have a very irregular outline. Similar findings were reported in ruminant (Perry et al., 1981; Wahba, 1985; Dellmann 1998).

The cells of the developing PI attained an alveolar appearance and were light stained. They conferred the PI an appearance of alternating dark and light areas. These results were supported by

the findings of Wahba (1985) in the buffalo and El-Gharbawy (1990) in the camel.

In the rat PI, ACTH-cells and the  $\alpha$ -MSH-cells first appeared on 18<sup>th</sup> gestational day while the  $\beta$ -MSH cells appeared on 17<sup>th</sup> gestational day (Dupouy and Dubois, 1975). Thus, it is noticeable that ACTH-cells appear in late pregnancy. Likewise, ACTH-cells were observed in the fetal porcine PD and PI at 40 days of gestation (Sasaki et al., 1992). In human, during the first half of pregnancy, some cells are easily recognizable owing to their cellular organelles. These cells may be responsible for the MSH secretion of human fetal anterior hypophysis (Dubois, 1973).

The cells of PI displayed a baso-philic staining affinity. Similar findings were reported by Salama and Deeb (1975); Prasad and Singh (1980) and Wahba (1985). These cells have variable affinities for the PAS reaction. Therefore, whereas some cells took deeper stain the other some displayed a lighter staining with PAS/OG procedure. This was in agreement with the observation of Prasad and Singh (1980).

The present findings showed that the PI was well differentiated and exhibited relatively high ratios of adrenocorticotrophs in the last trimester of gestation. This supports the possibility that the fetal PI may play a role in the initiation of parturition (Liggins et al. 1967). Additionally, the parturition can be induced within a few

days following synthetic corticotropin infusion into the intact (Liggins 1968) or hypo-physectomized (Jones et al. 1978) fetus.

In conclusion, the numbers of the MSH- and ACTH-cells increased toward the full term age. These cells represented the majority of cells of the PI while the chromophobes represented the less frequent cell type. It is worth noting that the increase in melanotrophs' numbers is simultaneous with the change in the skin and hair color in the full term calves through its effect on melanocytes, while the increased numbers of adrenocorticotrophs set up the adrenals of the newborn animals for facing the potential stresses during and after parturition.

## References

- Amano M, Takahashi A, Yamanome T, Oka Y, Amiya N, Kawauchi H, Yamamori K (2005): Immunocytochemical localization and ontogenic development of alpha-melanocyte-stimulating hormone (alpha-MSH) in the brain of a pleura-nectiform fish, barfin flounder. *Cell Tissue Res.*, 320(1):127-34.
- Attia HF (2008): Histogenesis of the pars nervosa in buffalo. *J Vet. Anat.*, 1(1):22-8.
- Bancroft J D, Cook HC, Stirling RW, Turner DR (1994): *Manual of Histological Techniques and their diagnostic applications*, 2<sup>nd</sup> ed. Churchill Livingstone, Edinburgh, London.
- Batista MA, Doerr-Schott J, Bello AR (1989): Immunohisto-chemical study on the development of the adeno-hypophysial cells in the lizard *Gallotia galloti*. *Anat Embryol (Berl)*, 180 (2):143-9.
- Boer K, Dogterom O, Pronker HF (1980): Pituitary content of oxytocin, vasopressin and  $\alpha$ -Melanocyte-stimulating hormone in the fetus of the rat during labour. 3. *Endocr.*, 86: 221-229.
- Chatterjee P (1976): Development and cytodifferentiation of the rabbit pars intermedia. II. Neonatal to adult. *J Anat.*, 122: 415-433.
- Dellman HD (1998): Endocrine system. In: *Textbook of Veterinary Histology*. Chapt. 15, 5<sup>th</sup> Edition, (Eds H D Dellmann and J Eurell, Williams and Wilkins). pp 287-302.
- Dianne McFarlane, Jill Beech, Alastair Cribb (2006): Alpha-melanocyte stimulating hormone release in response to thyrotropin releasing hormone in healthy horses, horses with pituitary pars inter-media dysfunction and equine pars intermedia explants. *Domestic Animal Endocrinol.*, 30(4): 276-288.
- Dorton AM (2000): The pituitary gland: embryology, physiology, and pathophysiology. *Neonatal Netw.*, 19(2): 9-17.
- Dubois P (1973): The cells responsible for the secretion of MSH in the human fetal antehypophysis. *Bull. Assoc. Anat.*, 57 (156): 77-82.
- Dupouy OP, Dubois MP (1975): Ontogenesis of the alpha-MSH, beta-MSH and ACTH cells in the foetal hypophysis of the rat. Correlation with the growth of the adrenals and adreno-

- cortical activity. *Cell Tiss. Res.*, 161(3): 373-384.
- Einarsdóttir IE, Silva N, Power DM, Smáradóttir H, Björnsson BT (2006): Thyroid and pituitary gland development from hatching through metamorphosis of a teleost flatfish, the Atlantic halibut. *Anat Embryol (Berl)*, 211(1):47-60.
- El-Gharbawy S M (1990): Developmental studies of the adenohypophysis of the one humped camel (*Camelus dromedarius*). A PhD thesis. Cairo University.
- Eurenus L, Darskar R (1975): Electron microscope studies on the intermediate lobe of the embryonic mouse. *Cell Tiss. Res.*, 164: 11-26.
- Ferrandino I, Grimaldi MC (2004): Immunohistochemical study of adenohypophysial cells during embryonic development in the reptile *Chalcides chalcides* (Squamata, Scincidae). *J Mol Histol.*, 35(1): 55-61.
- Heer T, Pozzi AG, Yovanovich CA, Paz DA (2009): Distribution pattern of neuropeptide Y in the brain, pituitary and olfactory system during the larval development of the toad *Rhinella arenarum* (Amphibia: Anura). *Anat Histol Embryol.*, 38(2):89-95.
- Howe A, Maxwell DS (1968): Electron microscopy of the pars intermedia of the pituitary gland in rat. *Gen Comp Endocrinol.*, 11: 169 -185.
- Jones CT, Kendall JZ, Ritchie JWK, Robinson JS, Thorburn GD (1978): Adrenocorticotrophin and corticosteroid changes during dexamethasone infusion to intact and Synacthen infusion to hypo-pysectomized fetuses. *Acta Endocrinol (Kbh)*, 87:203-211.
- Jubb KV, McEntee K (1955): Observations on the bovine pituitary gland. II. Architecture and cytology with special reference to basophil cell function. *Cornell Vet.*, 45: 593-641.
- Kawamura K, Kikuyama S (1998): Morphogenesis of the hypothalamus and hypophysis: their association, dissociation and reassociation before and after "Rathke". *Arch Histol Cytol.*, 61(3):189-198.
- Liggins GC (1968): Premature parturition after infusion of corticotrophin or cortisol into foetal lambs. *J Endocrinol.*, 42: 323-329.
- Liggins GC, Kennedy PC, Holm LW (1967): Failure of initiation of parturition after electrocoagulation of the pituitary of the fetal lamb. *Am J Obstet Gynecol.*, 98: 1080-1086.
- Martin CR (1976): The pituitary gland: In *Textbook of endocrine physiology* 1<sup>st</sup> ed. The Williams & Wilkins. Company Baltimore.
- Moriarty GC, Moriarty C M (1973): Ultrastructural localization of ACTH and MSH in rat and human pituitaries. *Anat. Rec.*, 175: 393.
- Naik DR, Dominic CJ (1972): The pituitary gland of the musk shrew a *Suncus murinus* L. (Insectivora), with special reference to the cytology of the adenohypophysis. *Am. J. Anat.*, 134: 145-165.
- Negm IM (1970): Development of the intermediate lobe of the rat pituitary and differentiation of its cells. *Acta Anat.*, 77: 422-437.

- Paino G, Langella M, Caputo G (1981): Vascular feature of the hypophysis in *Bubalus bubalus*. *Acta Anat.*, 110: 206-218.
- Perry RA, Robinson PM, Ryan GB (1981): Ultrastructure of the pars intermedia of the adult sheep hypophysis. *Cell Tiss. Res.*, 217: 211-223.
- Prasad G, Singh LP (1980): Histological and certain histochemical studies on the adenohypophysis of the non pregnant Indian buffalo (*Bubalus bubalis*). *Indian J. Anim. Sci.*, 50 (9): 710-717.
- Salama A, Deeb S (1975): The pituitary gland of Buffalo-Cow: A histomorphological study. *J. Egypt. Vet. Med. Assoc.*, 35 (2): 5-14.
- Sasaki F, Ichikawa Y, Yamauchi S (1992): Immunohistological analysis in the distribution of cells in the fetal porcine adenohypophysis. *Anat Rec.*, 233 (1):135-42.
- Sasaki F, Nishioka S (1998): Fetal development of the pituitary gland in the beagle. *Anat Rec*, 251(2): 143-51.
- Silman RE, Holland D, Chard T, Lowry PJ, Hope J, Rees LH, Thomas A, Nathanielsz P (1979): Adrenocorticotro-phin-related peptides in adult and foetal sheep pituitary glands. *J Endocrinol.*, 81: 19-34.
- Solov'ev GS, Bogdanov AV, Panteleev SM, Yanin VL (2008): Embryonic mor-phogenesis of the human pituitary. *Neurosci Beh Physiol.*, 38(8): 829-33.
- Wahba TM (1985): Studies on the function of pituitary gland of Egyptian water buffalo at various stages of development. M. Sc. Thesis. Cairo Univ.
- Wilson BF, Morgan MA (1980): Levels of K-Melanotrophin in the plasma and pituitary glands of fetal and juve-nile rats and in the plasma of adult female rats during pregnancy and lactation. *J. Endocrinol.*, 84: 363 – 370.



**Table(1):** Numerical values (means  $\pm$  SD) of melanotrophs and adreno- corticotrophs.

<b>CVRL (cm)</b>	<b>MSH cells</b>	<b>CVRL (cm)</b>	<b>ACTH cells</b>
<b>35</b>	11.6 $\pm$ 1.25	<b>75</b>	9.2 $\pm$ 1.30
<b>45</b>	16.4 $\pm$ 1.14	<b>78</b>	15.6 $\pm$ 1.29
<b>55</b>	22.2 $\pm$ 2.16	<b>81</b>	19.8 $\pm$ 1.64
<b>65</b>	31.4 $\pm$ 1.95	<b>84</b>	24.0 $\pm$ 2.45
<b>75</b>	37.0 $\pm$ 1.58	<b>87</b>	29.6 $\pm$ 1.95
<b>85</b>	41.8 $\pm$ 1.48	<b>90</b>	36.0 $\pm$ 1.87
<b>95</b>	49.4 $\pm$ 2.60	<b>95</b>	41.6 $\pm$ 1.82



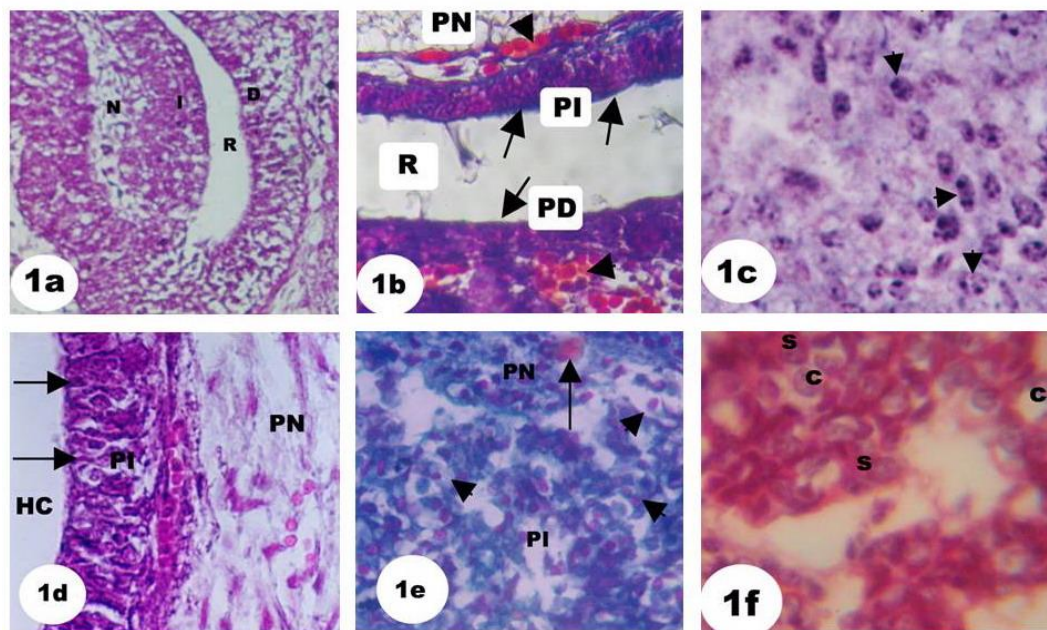

**Fig (1)**

**(a)** Pituitary gland, buffalo, H&E; 1.5cm CVRL, showing the primordial of the pars nervosa (N) and pars intermedia (I) separated from the pars distalis (D) by Rathke's pouch (R). **X40**

**(b)** Pituitary gland, buffalo, Crossmon's trichrome; 3 cm CVRL. Pars nervosa (PN) and intermedia (PI) separated from pars distalis (PD) by Rathke's pouch (R); developing blood vessels (arrowheads). **X40**

**(c)** Pituitary gland, buffalo, H&E; 4.5 cm CVRL; deeply stained cells with mitotic figures (arrowheads). **X20**

**(d)** Pituitary gland, buffalo, BR-AB-OFG; 6 cm CVRL, the columnar cells (arrows) of the hypophyseal cleft (HC), pars intermedia (PI), pars nervosa (PN). **X20**

**(e)** Pituitary gland, buffalo, OFG, 18 cm CVRL, cells arranged in short cords (arrowheads) in pars intermedia (PI), pars nervosa (PN), blood vessel (arrow). **X10**

**(f)** Pituitary gland, buffalo, H&E; 24 cm CVRL, the differentiated cells: chromophobes (c) and chromophils (s). **X4**



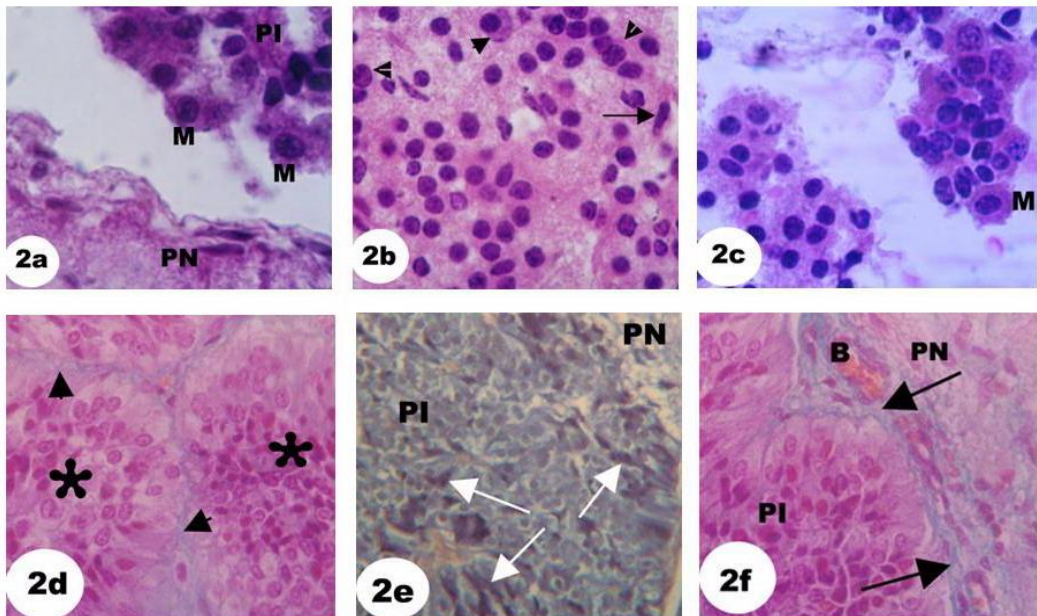

**Fig (2)**

**(a)** Pituitary gland, buffalo, H&E, 35 cm CVRL, the polyhedral melanotrophs (M) in pars intermedia (PI), pars nervosa (PN). **X40**

**(b)** Pituitary gland, buffalo, H&E, 50 cm CVRL, the different forms of the PI cells. Chromophobes (arrow), melanotrophs (arrowheads),. **X20**

**(c)** Pars intermedia, buffalo, H&E, 62 cm CVRL, the increased size of melanotrophs (M). **X40**

**(d)** Pituitary gland, buffalo, Crossmon's trichrome, 70 cm CVRL, the incomplete compartments (asterisks) of the PI, separated by thin CT septa (arrowheads). **X40**

**(e)** Pituitary gland, buffalo, Lead haematoxylin, 75 cm CVRL, pars nervosa (PN), the adrenocorticotrophs (arrows) of pars intermedia (PI). **X40**

**(f)** Pituitary gland, buffalo, Crossmon's trichrome, 80 cm CVRL, blood capillaries (B) in the CT septum (arrows) separating pars intermedia (PI) from pars nervosa (PN). **X100**



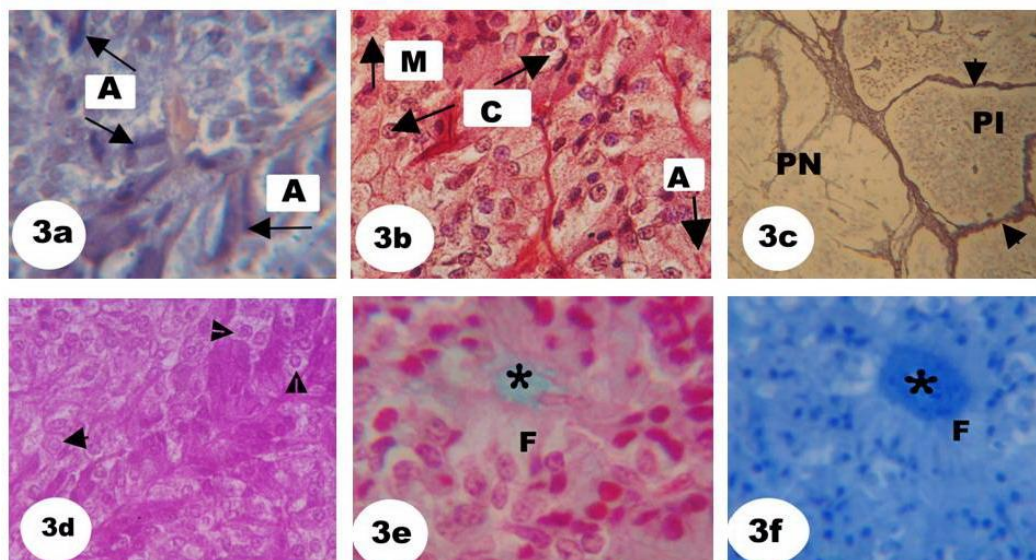

**Fig (3)**

**(a)** Pituitary gland, buffalo, Lead haematoxylin, 91 cm CVRL, the adenocorticotrophs (A). **X100**

**(b)** Pituitary gland, buffalo, PA-AB-PAS-OG, 90 cm CVRL, the arrangement of the adenocorticotrophs ( A ) , melanotrophs ( M ) and chromophobes ( c ). **X40**

**(c)** Pituitary gland, buffalo, Gomori reticulin, 93 cm CVRL, pars nervosa (PN); the stroma of the pars intermedia (PI), represented by thin reticular partitions (arrowheads). **X40**

**(d)** Pars intermedia, buffalo, PAS, 95 cm CVRL, variable PAS reactivity in the different PI cells: melanotrophs (arrowheads) and chromophobes (notched arrowheads). **X40**

**(e)** Pituitary gland, buffalo, BR-AB-OFG, 95 cm CVRL, the colloid materials (asterisk) in the follicle (F). **X40**

**(f)** Pars intermedia, buffalo, Toluidine blue, 95 cm CVRL, the colloid materials (asterisk) in the follicle (F) and different cell types. **X100**